

FIG. 1A

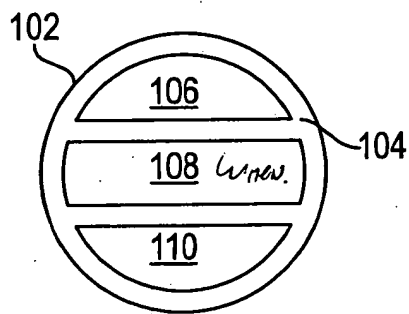

FIG. 1B

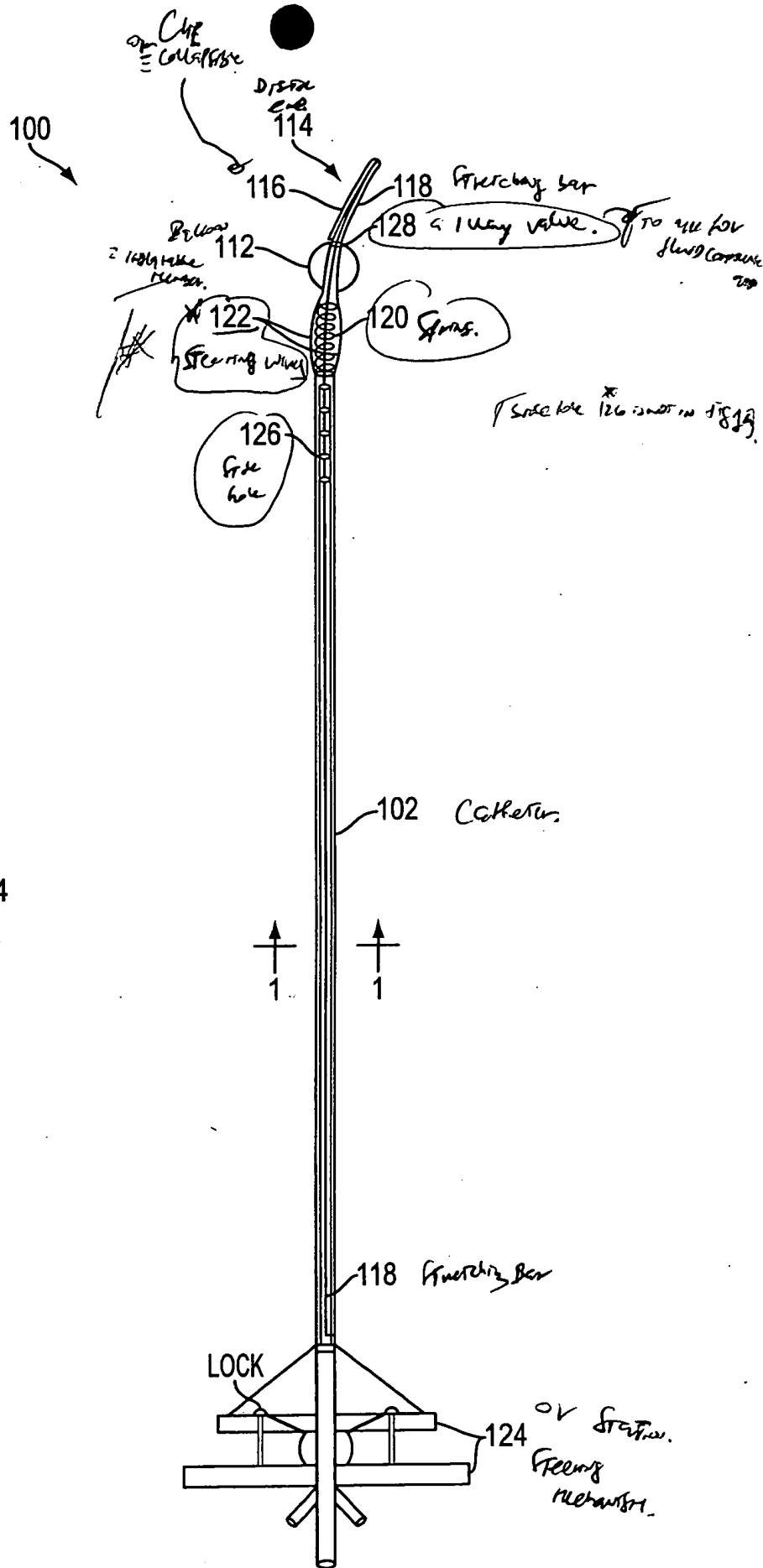

FIG. 1A





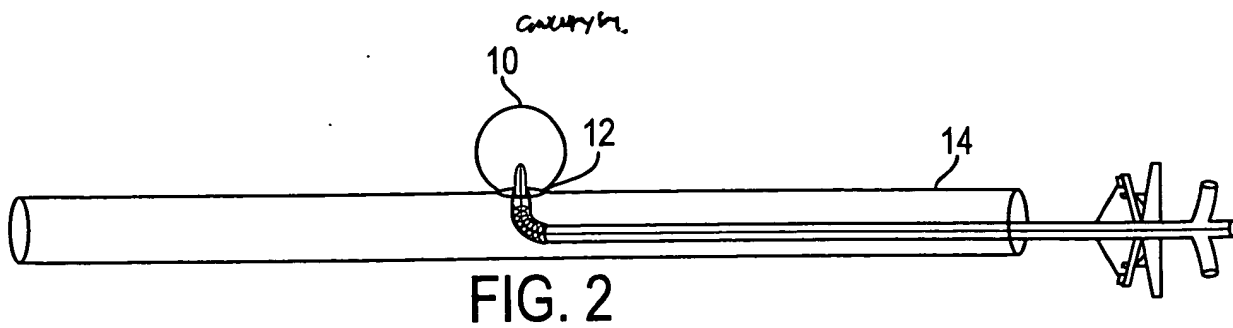

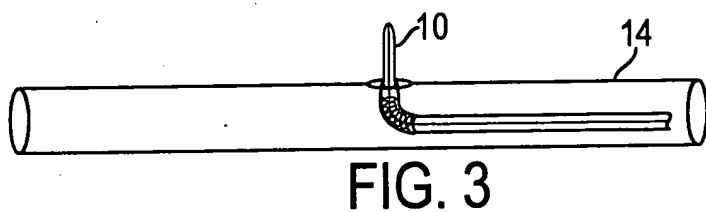

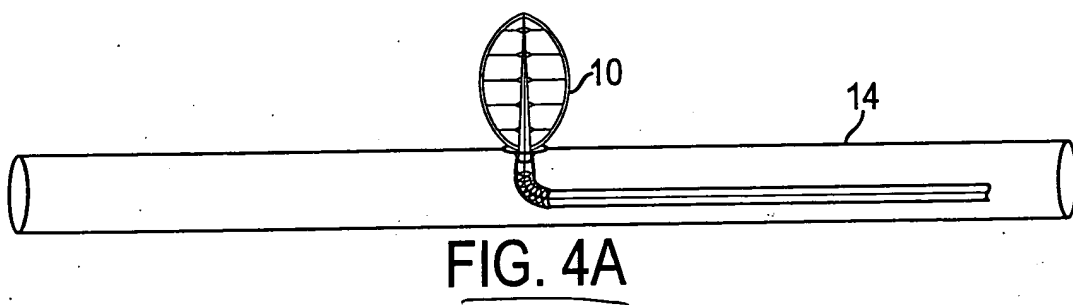

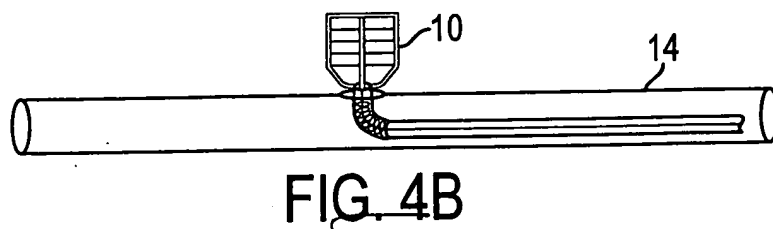

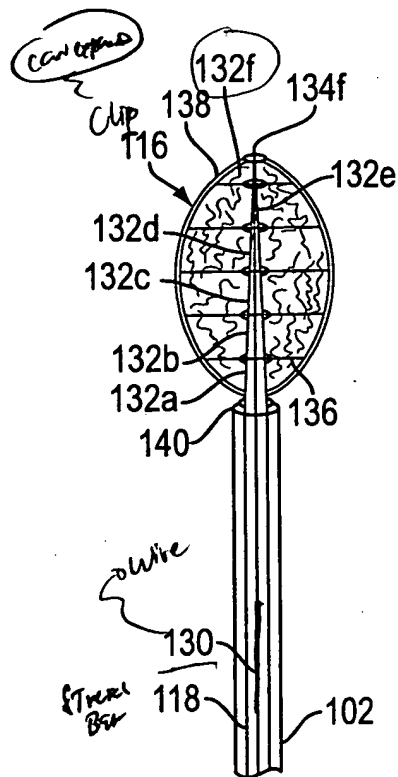

* FIG. 5A

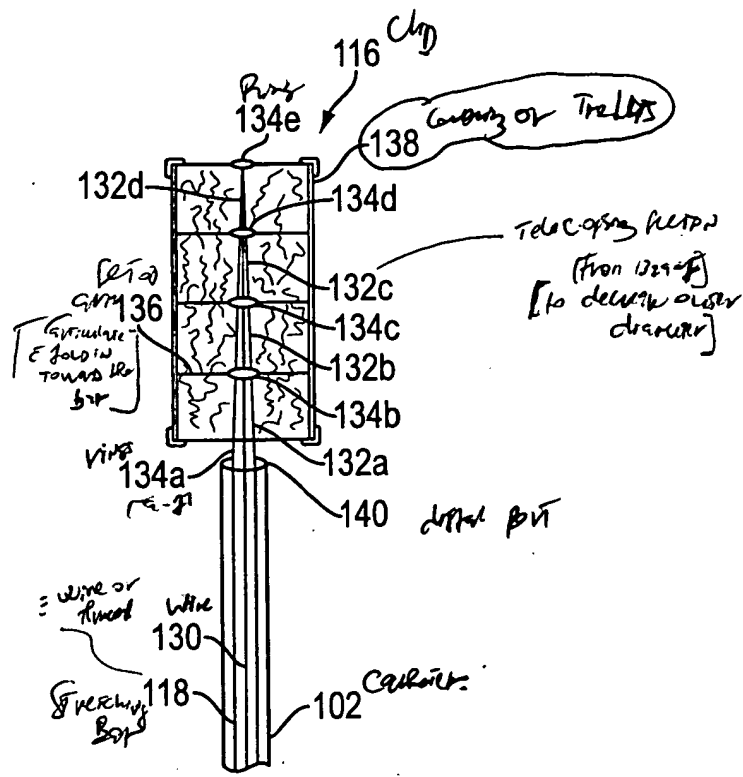

FIG. 5B *

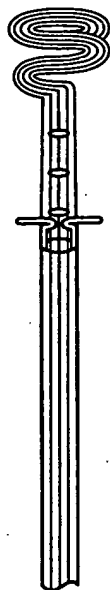

FIG. 6C

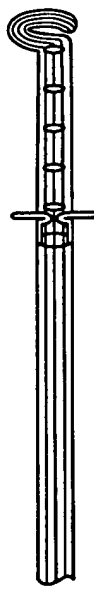

FIG. 6B



FIG. 6A

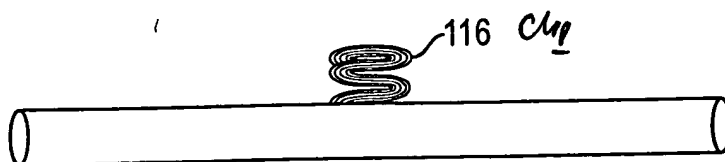

FIG. 7

[Vascular aneurysm after collapse.]

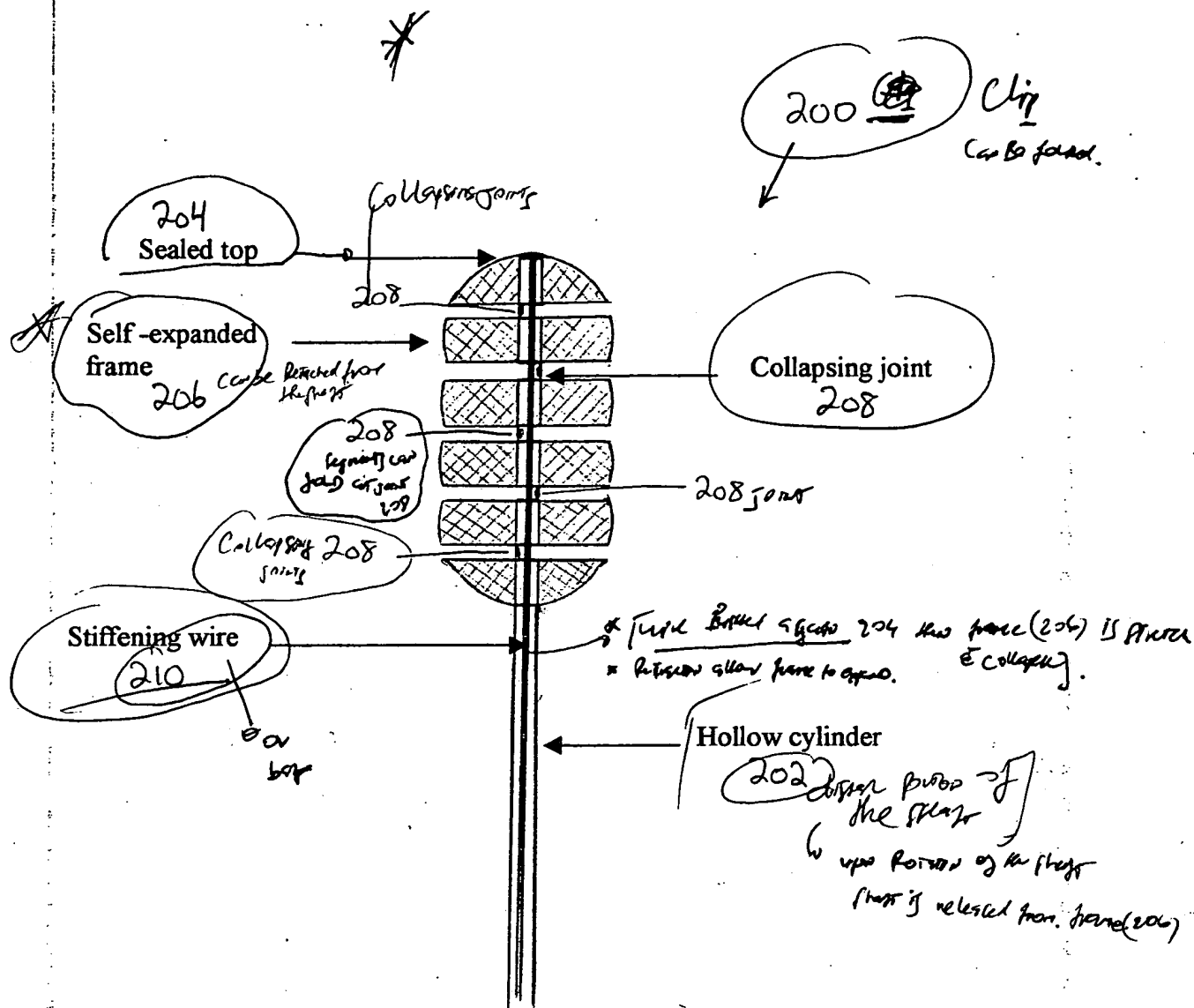

FIG. 8

(in a bent) (clip to tip an aneurysm in blood)
Vessel

FIG. 9

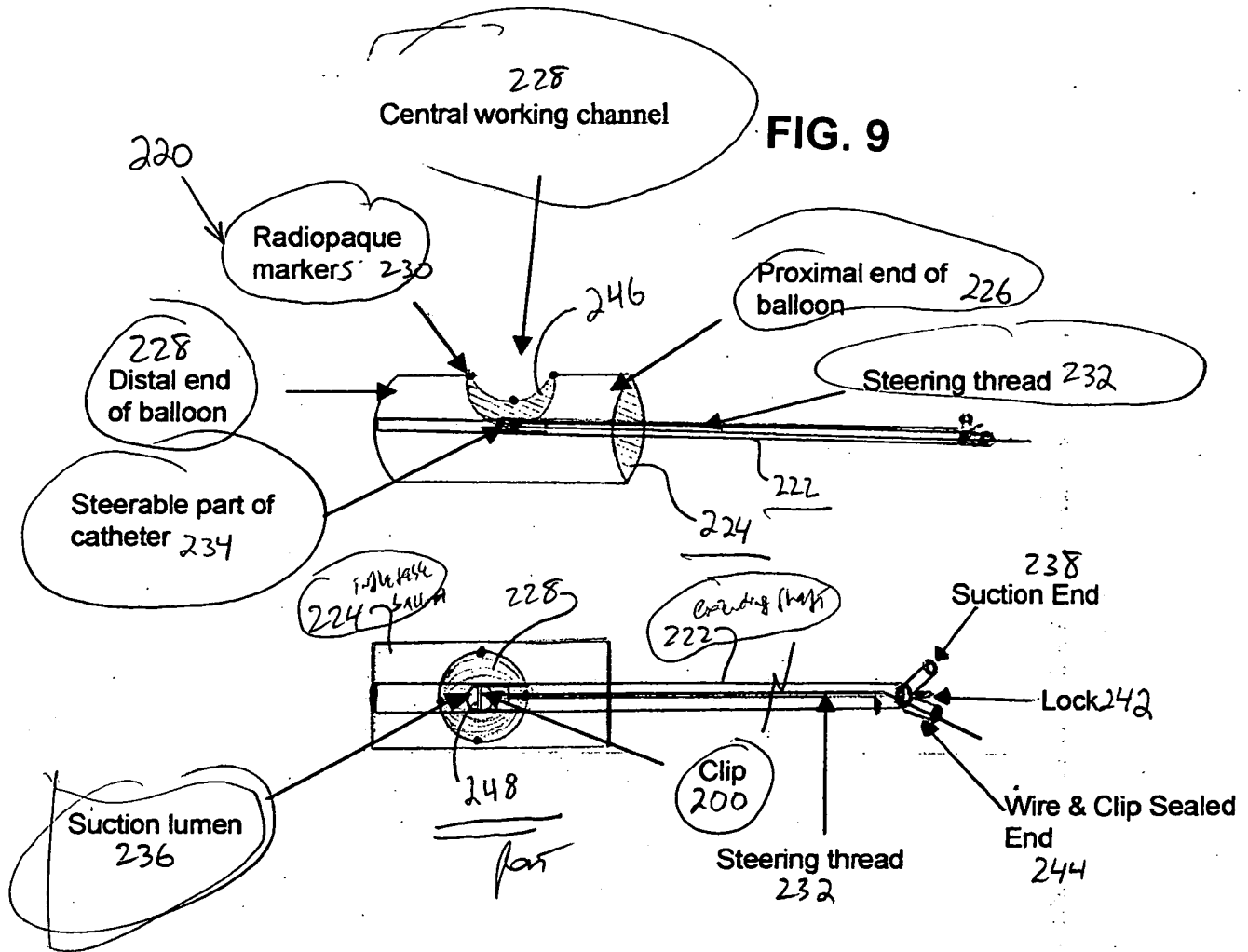

FIG. 10

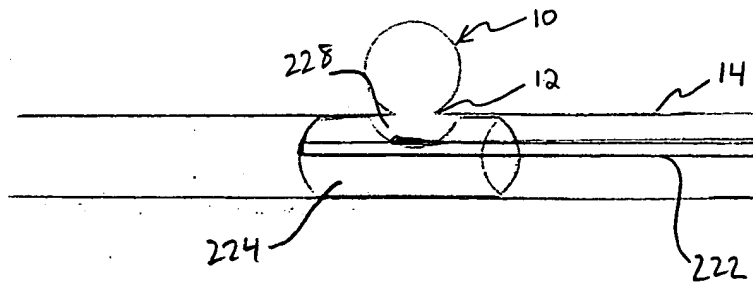

FIG. 11

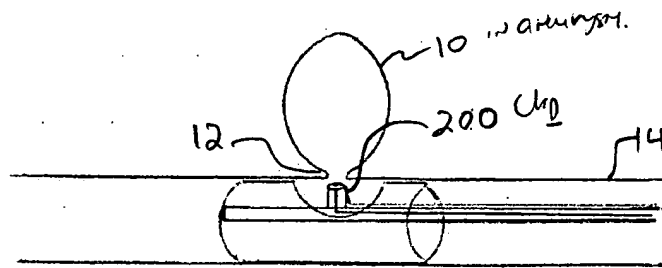

FIG. 12

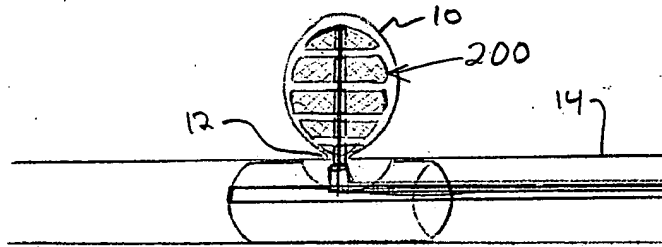

FIG. 13

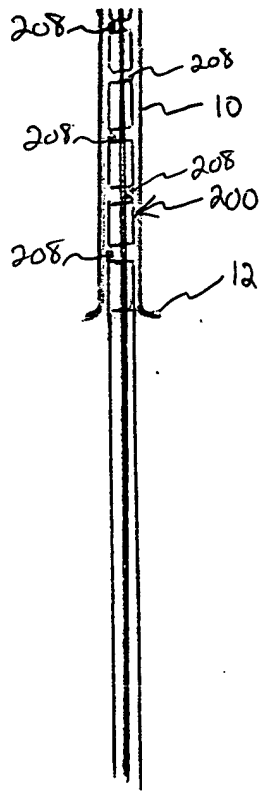

FIG. 14

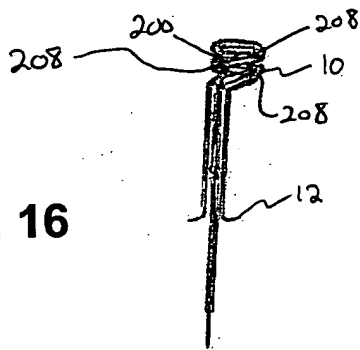

FIG. 16

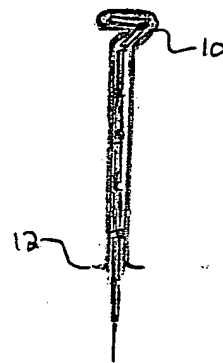

FIG. 15

FIG. 17

FIG. 18

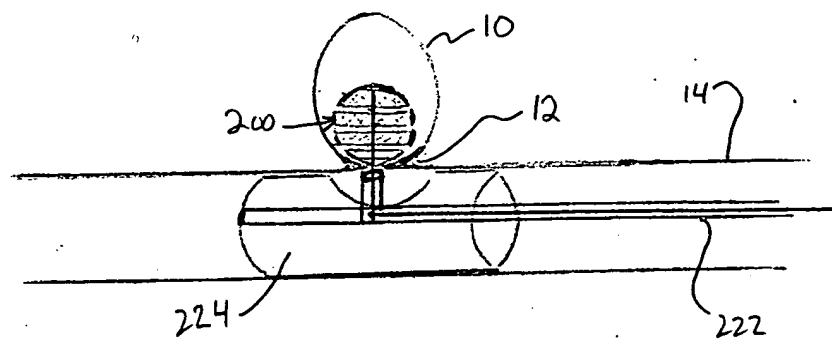

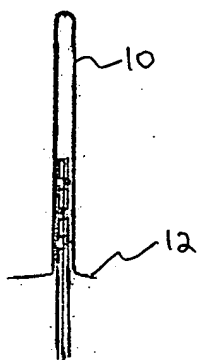

FIG. 19

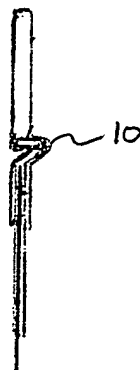

FIG. 20

FIG. 21



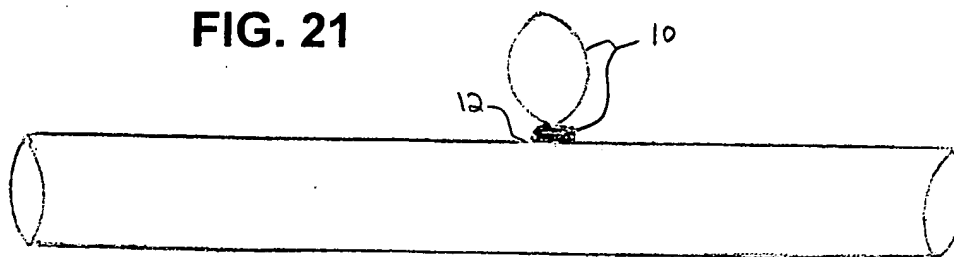

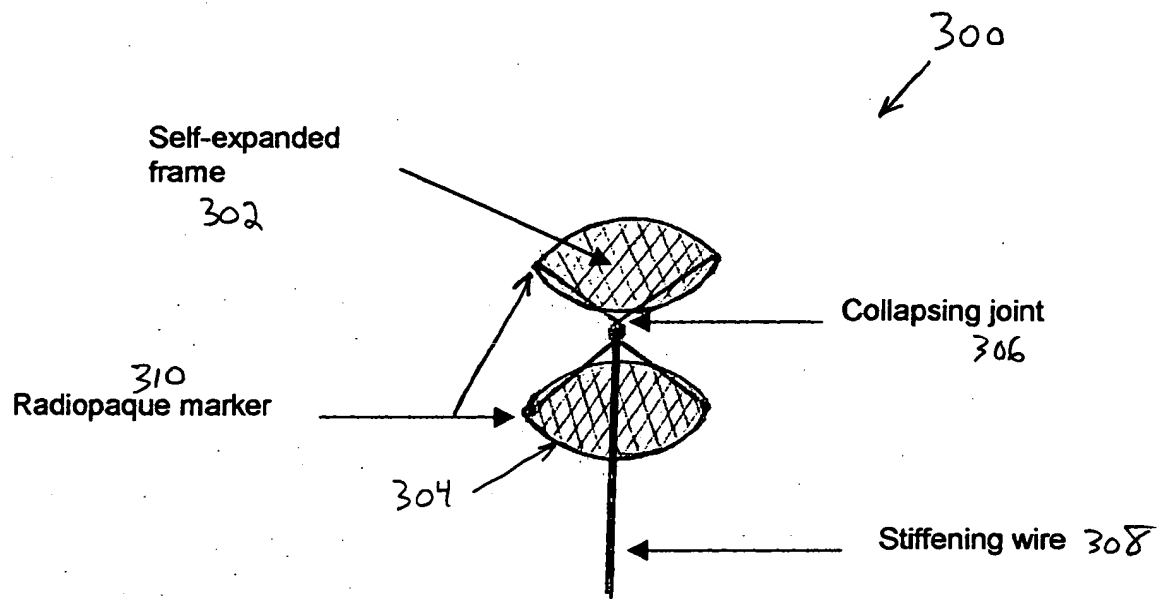

FIG. 22

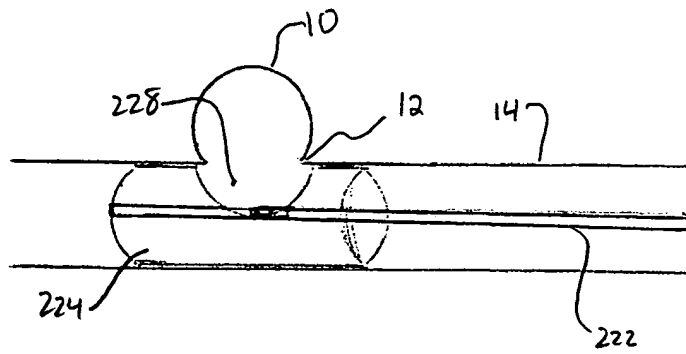

FIG. 23

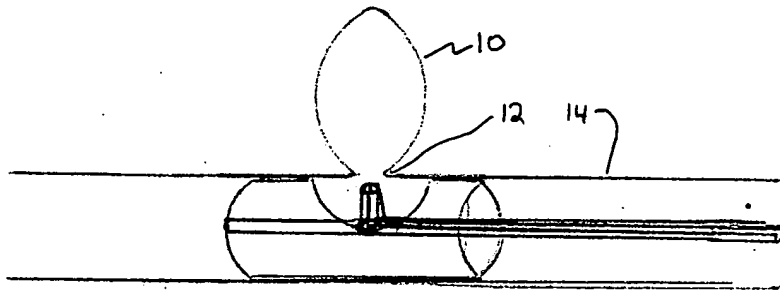

FIG. 24

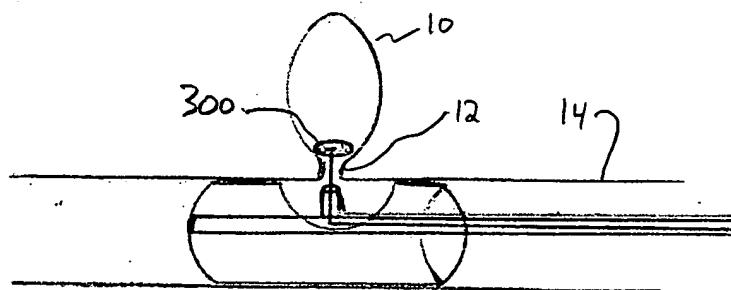

FIG. 25

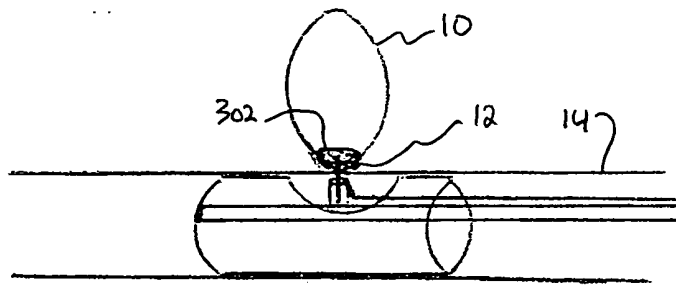

FIG. 26

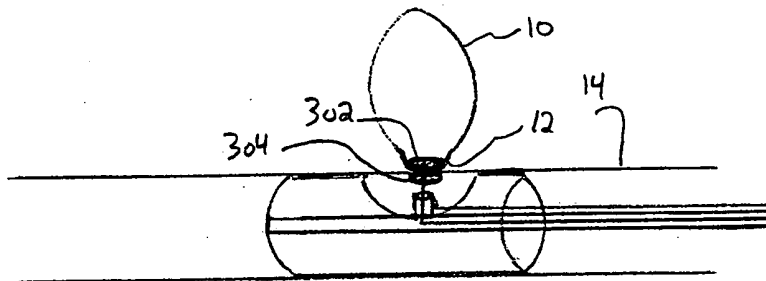

FIG. 27

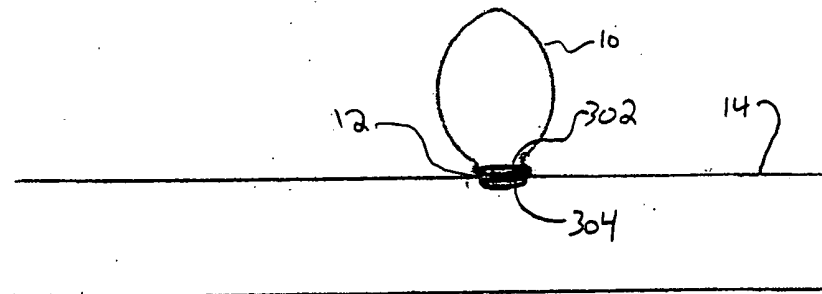

FIG. 28